EFFECTS OF 17 α -METHYLTESTOSTERONE AND *TRIBULUS TERRESTRIS* EXTRACT ON SEX RATIO AND GONADS HISTOLOGY OF RED TILAPIA HYBRID

M.A. Amer¹, Fatma M. Zaki², A. Tahoun² and M.M.Said²

¹Department of Animal Production, Faculty of Agriculture, Ain shams University, Cairo, Egypt ²Department of Aquaculture, Faculty of Fish Resources, Suez University, Suez, Egypt

SUMMARY

Tribulus terrestris extract and 17α -methyltestosterone were added into the diets of red tilapia fry with an initial average weight of $0.02 \pm 0.003g$ and an average length of 0.6 ± 0.012 cm to study their effects on sex reversal and gonads histology. Two *T. terrestris* extract treatments (1 and 2g/kg diet); three hormonal treatments of 17α -methyltestosterone (30, 60 and 100 mg/kg diet) were used in this study and a control group, the study lasted 112 days. Results showed that *T. terrestris* extract and 17α -MT has a potential effect on directing gonadal sex differentiation of red tilapia towards males depending on the dose applied. The highest male percentage 90% was obtained by 60 mg 17α -MT /kg diet followed by 2g *T. terrestris* / kg diet (84.40%). Histological examination of the gonads showed a clear deterioration in their structure as a result of hormonal therapy, the intensity of which increased with an increase in the hormonal dose. The effect from using a high dose of *T. terrestris* was slight. It can be concluded that the addition of *T. terrestris* extract and 17α -MT to the ration of red tilapia hybrid fry directs the gonads of red tilapia towards males and negatively affects the structure of the gonads.

Keywords: Red tilapia, gonads histology, 17a-methyltestosterone, Tribiulus terrestris, sex reversal

INTRODUCTION

Red tilapia has a high popularity worldwide due to its characteristics (high growth rates, attractive skin color, tolerance to high salinity, and relatively high price) (Thodesen *et al.*, 2013). *T. terrestris*, also called gokshura, is a medicinal plant used in many countries to treat sexual deficiencies (Bucci, 2000; Gauthaman *et al.*, 2002). The inclusion of *T. terrestris* extract in the diets of African catfish resulted in the production of high male populations (Turan and Cek, 2007). The treatment of newborn guppies with *T. terrestris* resulted in sex reversal of the fish, underwent spermatogenesis (Cek *et al.*, 2007). Moreover, many of the phytochemicals reported to stimulate testosterone secretion such as ginseng extract (Tsai *et al.*, 2003). *Tribulus terrestris* extract (TTE) causes increased testosterone level and improved sexual status (Gauthaman and Ganesan, 2008).

 17α -Methyltestosterone (17α -MT) is a synthetic androgen that has an anabolic effect as it promotes muscle growth and the development of the sexual characters in males. Rao and Rao (1983) obtained high percentages of male and sterile gonads in *C. carpio* after oral administration of 220 ppm 17α -MT during 131 days after hatching.

The objective of this study was to evaluate the effects of varying dietary levels of *T. terrestris* and 17α -MT on sex reversal and histological structure of gonads of red tilapia.

MATERIALS AND METHODS

Fish and experimental design

Red tilapia fry (Florida strain) aged two days were obtained from Kilo 21 hatchery belongs to the General Authority of Fish Resources Development (GAFRD), Alexandria, Egypt. Initial mean weight and length of experimental fish were 0.02 ± 0.003 g and 0.6 ± 0.012 cm, respectively. Eighteen circular plastic tanks (60 liter each) were stocked with red tilapia fry at 6 fry/l. The tanks were used as static bath with manual water change and were aerated with air stones. De-chlorinated tap water represents the fresh water source in the experiment and for water management at the beginning of the experiment; saline water (42 ppt) were obtained from Suez Gulf and transferred in plastic pails into the lab. Fish fry were acclimated from water salinity of 10 ppt to 0.5 ppt within 5 days. The experiment was conducted at aquaculture lab in the Faculty of Fish Resources, Suez University, Suez, Egypt. The experiment lasted for 112 days.

The experiment included 6 treatments, control group (T_1), two treatments of *Tribulus*. *Terrestris* extract at two concentrations 1 and 2g/kg diet (T_2 and T_3); three doses of 17 α -MT treatments 30, 60 and 100mg/kg diet (T_4 , T_5 and T_6) were applied; with three replicates for each treatment.

Experimental management

The addition of 17α -MT and *T. terrestris* extract into the diets were conducted according to Navarro-Martín *et al.* (2009). The control group fed a basal diet treated with ethanol only. Feeding for all experimental groups with 17α -MT and gokshura extract lasted for a period of 28 days and then all experimental fish were reared for an additional period of 14 weeks feeding on the basal diet only. A fine commercial powder feed containing 40% crude protein (Skritting Egypt[®]) was used for the first 28 days of the experiment, while pelleted (1.2 mm) commercial fish feed containing 30% crude protein (Grand Aqua[®]) were used for the rest of the experiment. Fish were fed five times a day at 15% of live body weight for 2 weeks, then the fish were fed three times daily at 10% to the end of the experiment. Samples of fish were weighed biweekly to adjust feed quantity. Water quality parameters were measured daily to ensure proper water quality for the experimental fish. The sex ratio was calculated by visual examination of the gonads in samples of 60 fish for each treatment. At the end of the trial period, the histology of the gonads was performed.

Histological examination

Specimens from gonads of fish (three fish from each replicate) were fixed in 10% formalin. Tissues were dehydrated in an ascending series of ethyl alcohol (70%, 80%, 90%, 95% and 100%), then cleared in xylol overnight and embedded in paraffin wax blocked and sectioned at 5-6µm. The gonads sections were stained with Haematoxylin-Eosin (H&E) and examined by "Zeiss" microscope. Three sections of each specimen were examined and photographed according to Drury and Wallington (1980).

Statistical analysis

Data were analyzed using Statistical Package for Social Science (SPSS) version 22 (2014). One-way ANOVA was applied to analyze the data (Basavaraja & Raghavendra, 2017). Duncan's test was used to determine the significance ($p \le 0.05$) of differences among experimental treatments.

RESULTS AND DISCUSSION

Sex ratio

The highest male percentage (p<0.05) was recorded for T_5 (60 mg 17 α -MT/kg diet) recording 90% (Fig. 1) followed by T_3 (2g *T. terrestris*/kg diet) recording (84.4%). The significantly lowest male percentage (p<0.05) was observed in the control group (T_1) recording only (46.7%). In the present study administration of 60 mg/kg diet of 17 α -MT produced high percentage of male. These results are in

Egyptian J. Nutrition and Feeds (2021)

agreement with the results obtained by Beaven and Muposhi (2012) and Ajiboye *et al.* (2015) who reported a 90 % male at 60 mg 17α -MT/kg diet. However, Sreenivasa and Prabhadevi (2018) reported a slightly lower male percentage of 86.66 in Nile tilapia fry compared to higher male percentages (93% to 100%) reported in Nile tilapia fry fed diet containing 60 mg/kg of 17α -MT (Ali *et al.*, 2011; Celik *et al.*, 2011 and El-Greisy and El-Gamal, 2012).

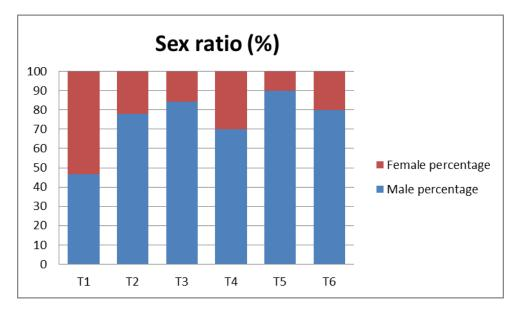

Figure (1). Percentages of males and females of red tilapia treated with different doses of 17α -MT or *T*. *terrestris* extract for 28 days then reared for 112 days as a trial period.

Administrating high dose (100 mg 17 α -MT/kg diet) reduced male percentage (80 %), which is in agreement with the results of Marjani *et al.* (2009) and Basavaraja and Raghavendra (2017), who reported lower male percentage of red tilapia fry exposed to 100 mg of 17 α -MT/kg feed compared to other lower doses. Wolf *et al.* (2004) reported that administration of 17 α -MT in fry fish diets suppresses the oogenesis process. Goudie *et al.* (1983) reported that high concentrations of 17 α -MT results in sterility, however, sub-optimal doses cause intersexes (Popma and Green, 1990).

Red tilapia fry treated with *T. terrestris* extract (2g/kg diet) recorded (84.4%) male percentage compared to (77.8%) in-group fed *T. terrestris* at $(1g/kg \text{ diet})_{\pm}$ which is in agreement with the results of Kavitha and Subramanian (2011) and Ghosal *et al.* (2015). Higher male percentage (91:97%) was achieved in tilapia fry fed diet containing 2g/kg of *T. terrestris* extract (Noor El Deen *et al.*, 2020; Ghosal and Chakraborty, 2020). The high male percentages obtained from the inclusion of *T. terrestris* extract in the sexually undifferentiated gonads of tilapia fry may be attributed to some phytochemical compounds in the plant extract. The phytochemical compounds such as steroidal saponin protodioscin may be regarded as androgenic bioactive phyto-constituent that inhibit the biological synthesis of estrogen by its action as aromatase inhibitor and antagonist to nuclear estrogen receptor in gonad germ cells (Rempel and Schlenk, 2008).

The higher effect of hormone on male percentage (90.0%) in 60 mg 17α -MT/ kg diets compared to male percentages of (84.4 and 77.8%) in fish groups treated with *T. terrestris* at (2 and 1 g₂ respectively) is agreed with the study of Omar *et al.* (2014) who recorded a significantly higher male conversion rate (92.30%) in the 60 mg 17α -MT/kg feed treatment compared to other *T. terrestris* extract treatments and the control group.

Pandian and Varadaraj (1990) and Phelps and Pompa (2000) stated that male conversion ratio influenced by many genetic and environmental factors including water temperature, degree of hormone solubility in the solvent, feeding protocol, salinity, photoperiod, stocking density, conditions at the

Amer et al.

storage of the hormone or the plant extract and also storage conditions of treated feed, and others). Consequently, all the previous factors should be considered to optimize sex-reversal to produce almost all male population of red tilapia, preferably over 98% male.

Histological examination of the gonads

Ovaries

Ovarian histology of red tilapia hybrid treated with different sex reversal treatments for 28 days then reared for 112 days is shown in Figure 2.

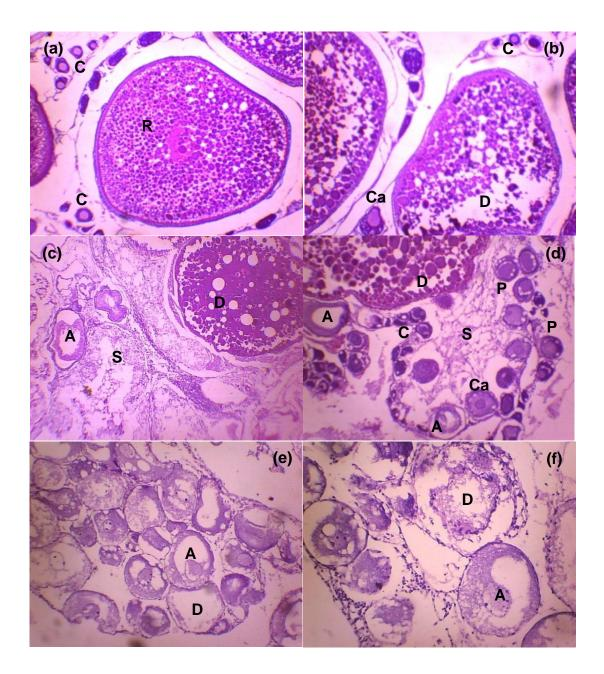

Figure (2): H&E stained ovarian sections of red tilapia treated for 28 days with *T. terrestris* and 17 α -MT after the whole experimental period of 112 days, X40. (a) control group; (b) 1g *T. terrestris* /kg diet; (c) 2g *T. terrestris* /kg diet; (d) 30 mg 17 α -MT/kg diet; (e) 60 mg 17 α -MT/kg diet; (f) 100 mg 17 α -MT/kg diet. R, ripe oocyte; C, chromatin nucleolar oocyte; Ca, cortical alveolar oocyte; De, degeneration of ripe oocyte; P, perinucleolar oocyte; A, atretic oocyte; S, stroma.

Egyptian J. Nutrition and Feeds (2021)

The histological examination of the ovary in the control group (Fig. 2a) showed high number of matured oocyte, some chromatin nucleolar oocytes and some cortical alveolar oocytes. The ovary of fish fed 1 g *T. terrestris* extract (Fig. 2b) showed degeneration of ripe oocyte; the ovary in fish group treated with 2g *T. terrestris* extract (Fig. 2c) showed degenerated ripe oocyte and attetic oocytes with large area of stroma. The ovary of fish treated with 30 mg 17α -MT (Fig. 2d) showed degenerated ripe oocytes and attetic follicles. Females treated with 60 mg 17α -MT and with 100 mg 17α -MT (Fig. 2e, f) showed almost attetic oocytes in different stages.

Ovarian histological examination of fish treated with *T. terrestris* showed degenerations in oocytes at both doses (1 and 2 g *T. terrestris* / kg feed), these results agree with Ugonna *et al.* (2018) as they observed the effect of pawpaw seed meals (PSM) on gonad histology of *O. niloticus* at doses of (0, 2, 4, 6 and 8g/kg) and found various forms of deformities in female gonads of the treated groups. Similar results were observed by Abdelhak *et al.* (2013), when PSM were incorporated in the diets of Nile tilapia at 120g/ kg diet. Different gonads deformities were also reported by Jegede (2010) and Jegede (2011), when *Hibiscus rosasinesis* leaves (at 3.0 g/kg) and *Aloevera* latex (2.0 ml/kg) were incorporated in the diet of Nile tilapia, respectively.

On contrast, Turan and Cek (2007) reported that there was no effect of *T. terrestris* extract on gonads of *C. gariepinus* treated by immersing the sexually undifferentiated fry in water containing the aqueous extract of *T. terrestris* at a dose of 0, 3, 6, or 9 g/30 L water for one month, where gonads of the treated fish were histologically similar to fish gonads in the control groups. The degeneration in oocytes resulted from the plant extract treatment may be attributed to the presence of oleanolic glycoside in some plant seeds (Das, 1980).

The histological observations of fish ovaries treated with 17α -MT hormone showed some degenerations in oocystes, these results are in agreement with Hirose and Hibiya (1968 a; b) in goldfish and rainbow trout, where they reported that using 17α -MT at a dose of 2.5 mg/kg diet caused degenerations in the fish ovaries and testes. Moreover, Higgs *et al.* (1977) observed signs of gonads degeneration in coho salmon treated with 17α -MT causing fish sterility. Also, Komen *et al.* (1989) reported that oral administration of 17α -MT in diets at 50 and 100 mg/L to common carp fry resulted in high percentages of sterile fish and caused severe malformations of fish. Sacobie and Benfey (2005) obtained similar observations when treated the diets of tilapia mossambica with 17α -MT at 50 mg/kg diet, as the histological examination showed some germ cells in the gonads of possible genetic females underwent oogenesis even after the effect of androgen, but were observed to be degenerated eventually.

Testis

Testicular histological sections of red tilapia hybrid treated with different sex reversal treatments for 28 days then reared for 112 days are shown in Figure 3. The histological examination of the testis in fish of the control group (Fig. 3a) showed the presence of spermatocytes, spermatids and spermatozoa in the lumen of seminiferous tubules. Testis in fish fed 1g and 2g *T. terrestris* extract (Fig. 3b) showed normal spermatogenetic stages, while fish fed diet containing 2g *T. terrestris* extract (Fig. 3c) showed testicular deterioration and germ cell degeneration. Fish treated with 30 mg 17 α -MT (Fig. 3d) showed the presence of spermatids and spermatozoa in seminiferous tubules and testicular lumens; while in males treated with 60 mg 17 α -MT (Fig. 3e) the testis showed mild reduction in all spermatogenic stages was observed in fish fed diet containing 100 mg 17 α -MT (Fig. 3f).

As the histological examination of testis in fish treated with *T. terrestris* extract showed normal spermatogenic stages, these observations agrees with Hassona *et al.* (2020), who recently observed that testes of males treated with 750 mg/kg diet *T. terrestris* for 45 days showed normal dilated seminiferous tubule filled with large amount of free spermatozoa in the lumen.

Amer et al.

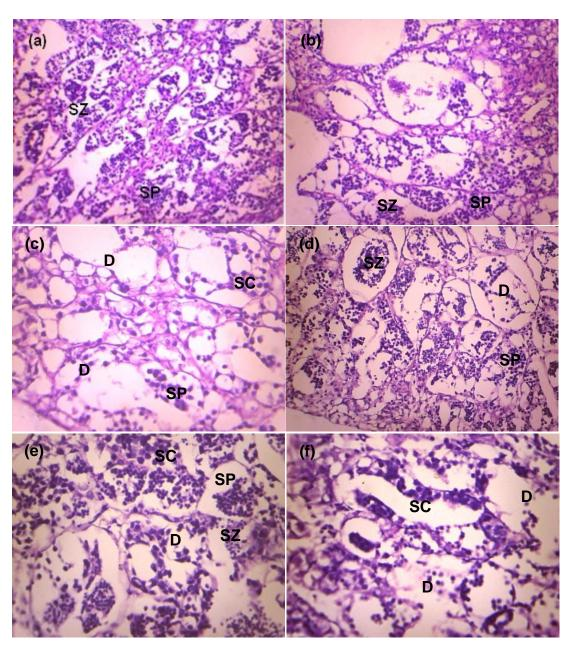

Figure (3): H&E stained testicular sections of red tilapia treated for 28 days with *T. terrestris* and 17α -MT after the whole experimental period of 112 days, X 40. (a) control group; (b) 1g *T. terrestris* /kg diet; (c) 2g *T. terrestris* /kg diet; (d) 30mg 17α -MT /kg diet; (e) 60mg 17α -MT /kg diet; (f) 100mg 17α -MT /kg diet. SC, spermatocytes; SP, spermatids and SZ, spermatozoa in the lumen of seminiferous tubules. Note the mild reduction (D) in in all spermatogenic stages in 60mg 17α -MT treated fish (e) and severe reduction in all spermatogenic stages in 100mg 17α -MT treated fish (f).

On contrast, Ugonna *et al.* (2018) evaluated the effect of PSM on gonad histology of *O. niloticus* at doses of (0, 2, 4, 6 and 8g/kg diet) for 28 days and observed significant effect of PSM on the gonads structure. Degenerative stroma was found in the fish fed with PSM at a dose of (2g/kg). However, histological examination of testis of fish treated with 17α -MT showed reduction in different spermatogenic stages at high doses (60 and 100mg/kg diet), similar results were obtained by Hirose and Hibiya (1968 a; b) in goldfish and rainbow trout, who reported that using 17α -MT at a dose of 2.5mg/kg diet caused degenerations in the fish ovaries and testes. Moreover, Macintosh *et al.* (1987) reported that the dose of 60mg 17α -MT /Kg diet caused degeneration in fish testes, which lowered the value of GSI and severe degeneration of testicular tissue of *O. niloticus* was observed by El-Nahal *et al.* (2019). Also,

Egyptian J. Nutrition and Feeds (2021)

El-Greisy and El-Gamal (2012) observed that *O. niloticus* fry testes of fish group treated with 40mg of 17α -MT/kg diet for 28 days showed slow development.

The presence of few oocytes in testicular sections of $30\text{mg} 17\alpha$ -MT treated fish indicating the existence of intersex, this agrees with Popma and Green (1990), who reported that sub-optimal doses of MT causes intersexes, however, high concentrations of the hormone results in sterility (Goudie *et al.* 1983).

The results of the present study clearly confirms that the inclusion of *T. terrestris* extract at 1g and 2g/kg of red tilapia fry diets and the oral administration of 17α -MT at 60mg/kg diet can achieve high masculinization percentage in tilapia population and negatively affected gonads structures at high doses. These results may help in optimizing seed production practices in red tilapia hatcheries in Egypt.

REFERENCES

- Abdelhak, E.M., F.F. Madkour, A.M. Ibrahim, S.M. Sharaf, M.M. Sharaf and D.A. Mohammed (2013). Effect of pawpaw (*Carica papaya*) seeds meal on the reproductive performance and histological characters of gonads in Nile tilapia (*Oreochromis niloticus*). International Journal of Advanced Research, 4: 34–37.
- Ajiboye, O.O., V.A. Okonji and A.F. Yakubu (2015). Effect of testosterone-induced sex reversal on the sex ratio, growth enhancement and survival of Nile tilapia (*Oreochromis niloticus*) fed coppens and farm produced feed in a semi flow-through culture system. Fisheries and Aquaculture Journal, 6(2): 1.
- Ali A.A., M.S.Yadem and R. Sovjak (2011). Effect of hormonal treatment on sex reversal of Nile Tilapia (*Oreochromis niloticus*) fry. Agricultura Tropica et Subtropica (Czech Republic), 44(1): 41–43.
- Basavaraja, N. and C.H. Raghavendra (2017). Hormonal sex reversal in red tilapia (*Oreochromis niloticus and Oreochromis mossambicus*) and inheritance of body colour in *O. mossambicus* and red tilapia: implications for commercial farming. Aquaculture international, 25(3): 1317–1331.
- Beaven, U. and V. Muposhi (2012). Aspects of a monosex population of *Oreochromis niloticus* fingerlings produced using $17-\alpha$ methyl testosterone hormone. Journal of Aquaculture and Research Development, 3(3): 1–5.
- Bucci, L.R. (2000). Selected herbals and human exercise performance. The American journal of clinical nutrition, 72(2): 624–636.
- Cek, S., F. Turan and E. Atik (2007). The effects of Gokshura, *Tribulus terrestris* on sex reversal of guppy, *Poecilia reticulata*. Pakistan journal of biological sciences, 10(5): 718–725.
- Celik, I., Y. Guner and P. Celik (2011). Effect of orally-administered 17α-methyltestosterone at different doses on the sex reversal of the Nile tilapia (*Oreochromis niloticus, Linneaus* 1758). Journal of Animal and Veterinary Advances, 10(7): 853–857.
- Das, R.P. (1980). Effect of papaya seeds on the genital organs and fertility of male rats. Indian Journal of Experimental Biology, 18: 408–409.
- Drury, R.A.B. and E.A. Wallington (1980). Preparation and fixation of tissues. Carleton's histological technique, 5: 41–54.
- El-Greisy, Z.A. and A. E. El-Gamal (2012). Monosex production of tilapia, *Oreochromis niloticus* using different doses of 17α-methyltestosterone with respect to the degree of sex stability after one year of treatment. The Egyptian Journal of Aquatic Research, 38(1): 59–66.
- El-Nahal Sara, S., M.A. Amer, M.F. Osman and T.A. Ali (2019). An assessment study of growth performance and gonads development of mono sex Nile tilapia in different age stages during the production period. 14th Conf. Agric. Develop. Res., Fac. of Agric., Ain Shams Univ., March, 2019, Cairo, Egypt. Special Issue, 27(1): 395–404.
- Gauthaman, K. and A.P. Ganesan (2008). The hormonal effects of *Tribulus terrestris* and its role in the management of male erectile dysfunction–an evaluation using primates, rabbit and rat. Phytomedicine, 15(1-2): 44–54.

- Gauthaman, K., P.G. Adaikan and R.N.V. Prasad (2002). Aphrodisiac properties of *Tribulus terrestris* extract (Protodioscin) in normal and castrated rats. Life sciences, 71(12): 1385–1396.
- Ghosal, I. and S.B. Chakraborty (2020). Production of monosex all-male Nile tilapia using ethanol extract of *Tribulus terrestris* seeds. In Proceedings of the Zoological Society, 73(2): 188–191.
- Ghosal, I., D. Mukherjee, C. Hancz and S.B. Chakraborty (2015). Efficacy of *Basella alba* and *Tribulus terrestris* extracts for production of monosex Nile tilapia, *Oreochromis niloticus*. Journal of Applied Pharmaceutical Science, 5(8): 152–158.
- Goudie, C.A., B.D. Redner, B.A. Simco and K.B. Davis (1983). Feminization of channel catfish by oral administration of steroid sex hormones. Transactions of the American Fisheries Society, 112(5): 670– 672.
- Hassona, N.N., M.M. Zayed, W.F. Eltras and R.A. Mohamed (2020). Dietary supplementation of *Tribulus terrestris* extract improves growth and reproductive performances of the male Nile tilapia (*Oreochromis niloticus*). Aquaculture Research, 51(10): 4245–4254.
- Higgs, D.A., U.H. Fagerlund, J.R. McBride, H.M. Dye and E.M. Donaldson (1977). Influence of combinations of bovine growth hormone, 17α-methyltestosterone, and L-thyroxine on growth of yearling coho salmon (*Oncorhynchus kisutch*). Canadian Journal of Zoology, 55(6): 1048–1056.
- Hirose, K. and T. Hibiya (1968a). Physiological studies on growth-promoting effect of protein-anabolic steroids on fish. I. Effects on goldfish. Bulletin of the Japanese Society of Scientific Fisheries, 34: 466–472.
- Hirose, K. and T. Hibiya (1968b). Physiological studies on growth-promoting effect of protein-anabolic steroids on fish. II. Effects of 4-chlorotestosterone acetate on rainbow trout. Bulletin of the Japanese Society of Fisheries Science, 34: 473–481.
- Jegede, T. (2010). Control of reproduction in *Oreochromis niloticus* (Linnaeus, 1758) using *Hibiscus rosa-sinensis* (Linn.) leaf meal as reproduction inhibitor. Journal of Agricultural Sciences, 2: 149–154.
- Jegede, T. (2011). Effects of Aloe vera (*Liliaceae*) on the gonad development in Nile tilapia (*Oreochromis niloticus*, Linnaeus, 1758). In: Proceedings of the 9th International symposiums on tilapia aquaculture. Eds K. Fitzsimmons and L. Liping, Shanghai, China. Pp. 222–227.
- Kavitha, P. and P. Subramanian (2011). Effect of *Tribulus terrestris* on monosex production in *Poecilia latipinna*. Current Science, 101(1): 100–104.
- Komen, J., P.A.J. Lodder, F. Huskens, C.J.J. Richter and E.A. Huisman (1989). Effects of oral administration of 17α-methyltestosterone and 17β-estradiol on gonadal development in common carp, *Cyprinus carpio* L. Aquaculture, 78(3-4): 349–363.
- Macintosh, D.J., T.B. Singh, D.C. Little and P. Edwards (1987). Growth and sexual development of 17αmethyltestosterone-and progesterone-treated Nile tilapia (*Oreochromis niloticus*) reared in earthen ponds. In 2nd International Symposium on Tilapia in Aquaculture, ICLARM Conference Proceedings, 15: 457–463.
- Marjani, M., S. Jamili, P.G. Mostafavi, M. Ramin and A. Mashinchian (2009). Influence of 17-alpha methyl testosterone on masculinization and growth in tilapia (*Oreochromis mossambicus*). Journal of Fisheries and Aquatic Science, 4(1): 71–74.
- Navarro-Martín, L., M. Blázquez and F. Piferrer (2009). Masculinization of the European sea bass (*Dicentrarchus labrax*) by treatment with an androgen or aromatase inhibitor involves different gene expression and has distinct lasting effects on maturation. General and Comparative Endocrinology, 160(1): 3–11.
- Noor El Deen, A.I., M.S. Zaki and M.E. Shafi (2020). Assessment *Tribulus terrestris* on sex-reverse on Nile tilapia with respect to its chemical composition. Researcher Journal, 12(3): 6–11.
- Omar, E.A., M.I. Yousef, T.M. Srour and A.T. Mansour (2014). Effect of dietary natural phytochemicals on sex-reversal, growth performance, feed utilization and body composition of Nile tilapia (*Oreochromis niloticus*) fry. Journal of Advance Agricultural Research, 19: 428–441.
- Pandian, T.J. and K. Varadaraj (1990). Techniques to produce 100 percent male tilapia. Naga, the ICLARM Quarterly, 13(3): 3–5.

- Phelps, R.P. and T.J. Popma (2000). Sex reversal of tilapia. Tilapia Aquaculture in the Americas, 2: 34–59.
- Popma, T.J. and B.W. Green (1990). Sex reversal of tilapia in earthen ponds. International conference for Aquaculture and Aquatic Environments Res. And Development. Series No.35, Auburn University, Alabama, Pp: 15.
- Rao, H.S. and G.S. Rao (1983). Hormonal manipulation of sex in the common carp, *Cyprinus carpio* var. communis (Linnaeus). Aquaculture, 35: 83–88.
- Rempel, M.A. and D. Schlenk (2008). Effects of environmental estrogens and antiandrogens on endocrine function, gene regulation, and health in fish. International Review of Cell and Molecular Biology, 267: 207–252.
- Sacobie, C.F. and T.J. Benfey (2005). Sex differentiation and early gonadal development in brook trout. North American Journal of Aquaculture, 67(3): 181–186.
- SPSS, Statistical Package for the Social Sciences, version 22, (2014). IBM Corp. Released 2013. IBM SPSS Statistics for Windows, Armonk, NY: IBM Corp.
- Sreenivasa, V. and L. Prabhadevi (2018). Optimization of hormone induced all male production of Oreochromis niloticus under laboratory condition at Ambo, Ethiopia. Acta Scientific Agriculture, 2(4): 16–21.
- Sreenivasa, J., M. Rye, Y.X. Wang, S.J. Li, H.B. Bentsen, M.H. Yazdi and T. Gjedrem (2013). Genetic improvement of tilapias in China: genetic parameters and selection responses in growth, survival and external color traits of red tilapia (*Oreochromis spp.*) after four generations of multi-trait selection. Aquaculture, 416: 354–366.
- Thodesen, J., M. Rye, Y.X. Wang, S.J. Li, H.B. Bentsen, M.H. Yazdi and T. Gjedrem (2013). Genetic improvement of tilapias in China: genetic parameters and selection responses in growth, survival and external color traits of red tilapia (*Oreochromis spp.*) after four generations of multi-trait selection. Aquaculture, 416: 354-366.
- Tsai, S.C., Y.C. Chiao, C.C. Lu and P.S. Wang (2003). Stimulation of the secretion of luteinizing hormone by ginsenoside-Rb1 in male rats. Chinese Journal of Physiology, 46(1): 1–8.
- Turan, F. and S. Cek (2007). Masculinization of African catfish (*Clarias gariepinus*) treated with gokshura (*Tribulus terrestris*). The Israeli Journal of Aquaculture Bamidgeh, 59: 224–229.
- Ugonna, B. O., S.G. Solomon, S.O. Olufeagba and V.T. Okomoda,(2018). Effect of Pawpaw, *Carica papaya* seed meal on growth and as a natural sex-reversal agent for Nile tilapia. North American Journal of Aquaculture, 80(3): 278–285.
- Wolf, C. J., G.A. LeBlanc and Jr,L.E.Gray (2004). Interactive effects of vinclozolin and testosterone propionate on pregnancy and sexual differentiation of the male and female SD rat. Toxicological Sciences, 78(1): 135–143.

Amer et al.

تأثير استخدام مستخلص نبات الحسك Tribulus Terrestris وهرمون 17 ألفا ميثيل تستوستيرون على النسبة الجنسية وتطور أنسجة الغدد التناسلية في هجن البلطي الأحمر

> محمد عبد الباقى عامر¹، فاطمة محمد زكى²، العزب طاحون²، محمد محمد سعيد² اقسم الإنتاج الحيوانى، كلية الزراعة، جامعة عين شمس؛

فقسم الاستزراع المائى، كلية الثروة السمكية، جامعة السويس

تهدف الدراسة الحالية إلى إنتاج البلطى الأحمر وحيد الجنس (ذكور فقط) عن طريق إضافة مستويات مختلفة من هرمون الميثيل تستوستيرون ومستخلص نبات الحسك إلى عليقة زريعة البلطى الأحمر، ودراسة أثر هذه الإضافات على النسبة الجنسية والفحص النسيجى للغدد الجنسية للأسماك. تمت إضافة مستخلص نبات الحسك و17 ألفا ميثيل تستوستيرون إلى النظام الغذائي لزريعة البلطي الأحمر بمتوسط وزن أولي يبلغ 20.0 ± 0.000 جم ومتوسط طول 6.6 ± 2000 سم. استخدمت للدراسة مستويان من مستخلص نبات الحسك (1 و2 جم/كم علف) وثلاثة تركيزات هرمونية من α17 ميثيل تستوستيرون (30، 60 و100 ملجم/ كجم) ومجموعة مقارنة بدون إضافات، واستمرت الدراسة لمدة 121 يومًا. أوضحت النتائج وجود تأثير لكل من مستخلص نبات الحسك و71 ألفي الخام في البلطي الأحمر تجاه الذكور وفقاً للجرعة. تم الحصول على أعلى نسبة ذكور 90% في معاملة 60 مجم/ كجم على توجيه الجنس في البلطي الأحمر تجاه الذكور وفقاً للجرعة. تم الحصول على أعلى نسبة ذكور 90% في معاملة 60 مجم/ كجم على يوجيه الجنس تشتد حدته بزيادة مستوى الهرمون وكان التأثير السلبى الناتج عند استخدام جرعة عالية الهرمية الهونية مستخلص نبات الحسك ألم مون وكان التأثير السابى الناتج وجود تأثير لكل من مستخلص نبات الحسك و 100. موافقات، واستمرت الدر اسة لمدة 121 يومًا. أوضحت النتائج وجود تأثير لكل من مستخلص نبات الحسك و 100 ملام لا في البلطي الأحمر تجاه الذكور وفقاً للجرعة. تم الحصول على أعلى نسبة ذكور 90% في معاملة 60 مجم/ته MT كل كوم على الم تشد حدته بزيادة مستوى الهرمون وكان التأثير السلبى الناتج عند استخدام جرعة عالية من نبات الحسك طويا. أن إضافة مستخلص نبات الحسك أو م17 MT إلى علائق يرقات هجن البلطي الأحمر يوجه مناسل البلطي الأحمر إلى الذكور ولكن يحدث تأثيرات مستخلص نبات الحسك أو مراته المسماك المعاملة خصوصا عند استخدام جرعة عالية من نبات الحسك طويا. إن إخلان